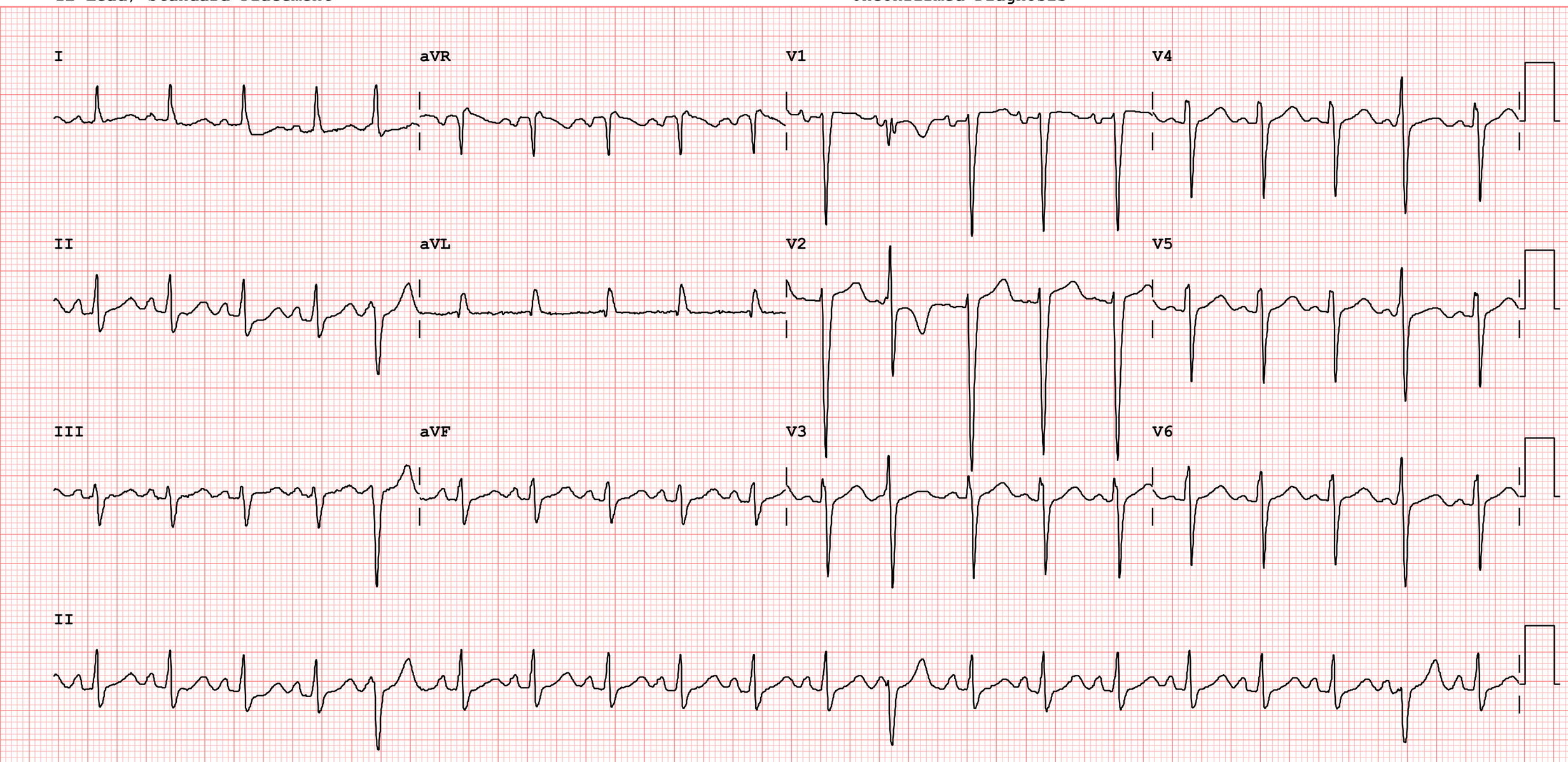
NAFEES PASHA 27/07/2021 17:45:27

29 Years Male SRINIVASA HEART CENTRE,HNK,WGL.

Rate	121	. SINUS TACHYCARDIA	rate> 99
RR	496	. MULTIPLE VENTRICULAR PREMATURE COMPLEXES	V complexes w/ short R-R intervls
PR	149	. BORDERLINE ST ELEVATION, ANTERIOR LEADS	ST >0.15mV in V1-V4
QRSD	101		
QT	325		
QTcB	461		
QTcF	411		
--AXIS--			
P	69		
QRS	-10		
T	66		

- ABNORMAL ECG -

12 Lead; Standard Placement Unconfirmed Diagnosis



Device: Speed: 25 mm/sec Limb: 10 mm/mV Chest: 10.0 mm/mV F 60~ 0.15-150 Hz 100B CL P?